

Patient Name	Mr. GHULAM HASSAN	Client Name	New Unique Diagnostic Center, Jammu & Kashmir	Specimen Received	10/02/2019
Age/Sex	60/M	Client Code	MolQ1833P	Specimen Type	Tissue
Patient ID	011902100055	Ref. Doctor	SCIENTIFIC LAB SUMBAL	Collection Date	11/02/2019
Specimen ID	MOLQ/B-223/19			Report Date	15/02/2019

SURGICAL PATHOLOGY REPORT

HEMORRHOIDS

DIAGNOSIS

HEMORRHOIDS

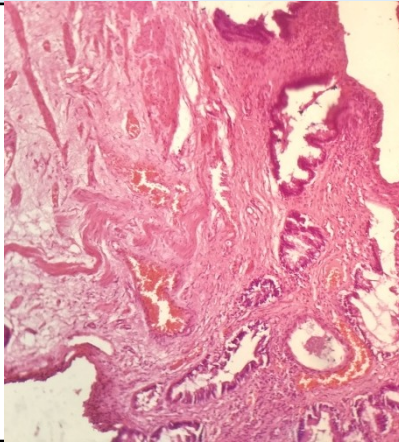

SPECIMEN
Hemorrhoids

GROSS
Received 1x1cm greyish white tissue piece

Microscopy

- Section examined shows submucosal glands, fibro collagenous tissue with blood vessels.No granuloma and no malignant cells seen.

Note : All biopsy specimen will be stored for 15 (fifteen)days, block and slides for 5(five) years only from the time of receipt at the laboratory. No request ,for any of the above ,will be entertained after the due date.

Reference

- Rosai and Ackerman's Surgical Pathology.
- Modern Surgical Pathology.

Gulshan Yadav, MD
Consultant Pathologist