

DR. RAJESH GOYAL

3S, MD (Radio Diagnosis)
 Consultant Radiologist
 In. No. HMC - 6713

Resident - Dr. Ram Manohar Lohia Hospital, New Delhi
 Dr. Rajendra Agarsen Hospital, New Delhi

DR. RITU JAIN

3S, MD (Obst. & Gynae.)
 In. No. HMC - 6712

Resident - Dr. Ram Manohar Lohia Hospital, New Delhi
 IMS, Rohtak

K. LAL
ULTRASOUND
 &
IMAGING CLINIC

Patient Name: Mithlesh w/o Amit
Age: 34Y/F

Date: 12 February 2019
Ref. By: Dr. Kiran Yadav

Part Examined: LOWER ABDOMEN

- Fetal Location : Intrauterine
- Fetal presentation : Cephalic
- Fetal No. : Single
- Cardiac Pulsation : Present, Regular (155BPM)
- Placental Location : Anterior, low lying (reaching upto the internal OS at present)
- Maturity : Umbilical cord is three vessel.
- Amniotic Fluid Volume : Grade 0
- Fetal Maturity : Adequate
- BPD : 25mm
- FL : 9.0mm
- AC : 70mm
- HC : 84mm
- EDD : 16/08/2019
- Average : 13wks 4days
- Estimated Fetal weight : 71g+-15%
- Fetal abnormality (Cranium, Spine & abdomen) : None obvious
- Nuchal translucency : 1.3mm (Normal)
- Nasal bone : 2.1mm (Normal)
- Cervical length : 34.5mm.

DOB 26/10/82
 LMP = 16/11/18
 IVF = NO
 Smoking = 2 NO
 wt. = 67kg
 fetus = 1 live 4 year old
 1 dead in accident
 Diabetes = NO
 Trisomy = NO

On Duplex Doppler Study:-

- Ductus venosus shows normal flow pattern.

Imp. Single intrauterine live fetus of 13wks 4days mean gestational age.

ADV: Repeat at 20weeks for congenital malformation

This is a Level I scan. All congenital anomalies cannot be picked up on ultrasound scan. For further detailed scanning for anomalies as per IUPUI recommendations, the patient is recommended to undergo a Level II anomaly scan (with appointment only). I declare that I have neither detected nor disclosed the sex of fetus of this pregnant women to any body.

DR. RAJESH GOYAL
 RADIOLOGIST

गर्भवती महिला की घोषणा
 मैं सुश्री Mithlesh w/o Amit (गर्भवती महिला का नाम) घोषणा करती हूँ कि मैंने अल्ट्रासोनोग्राफी छाया चित्रण आदि करवाकर अपने स्वयं का लिंग जाँच नहीं कराया है। भ्रूण लिंग के विषय में हमारी डाक्टर से कोई बातचीत नहीं हुई है।



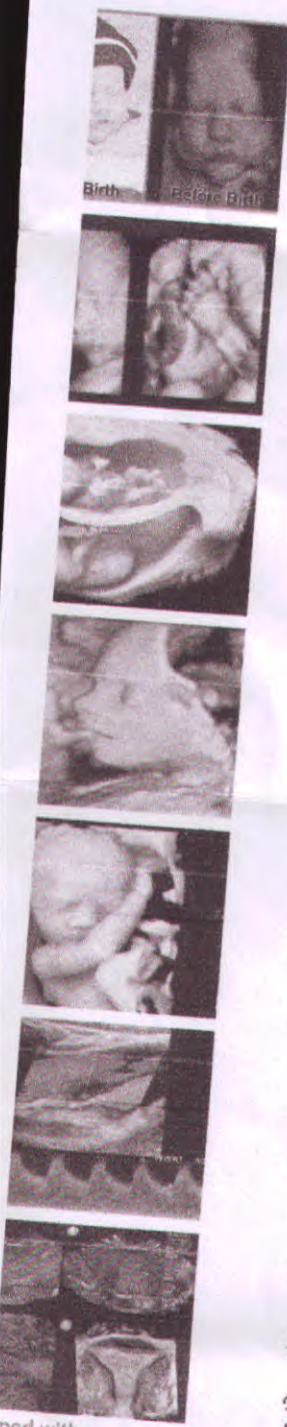

ped with :
 SON E8
 SON E6 Radiance
 ing R7
 al X-Ray

बचाओ
 Save Child

गर्भवती महिला के इस्तफ़ार/अंगूठा



PUSHPANJALI HOSPITAL

(A Unit of Pushpanjali Medicare PVT.Ltd)

Rajesh Pilot Chowk, Garhi Bolni Road, Rewari 123401 (Haryana) India

Phone No:- +911274-263300, 260021, 260521 Email: Pushpanjalihospitalrewari@gmail.com

CIN :- U85110DL1987PTC207727



DR. ROOM NO :-

PT. Name	: Mrs. MITHLESH YADAV	Date	: 04/02/2019 11:35:09 AM
Age	: 35-5-24 Y/M/D	Sex	: Female
Reg No	: UHID011225	Mobile No	: 7082917601
Consultant	: DR. KIRAN YADAV	Fees	: 200.00
Department	: GYNEACOLOGIST	Bill No	: OP18037916
OPD NO	: 3/	Receipt Time	: 11:35AM
Address	:	User Name	: KALPANA YADAV

Diagnosis :- Gy P L, A = Rules

Investigation :-

16/11/18

110/76 mmHg

11 wk 3 days

76/mic

wk 6.5 wk

Pr. Mvst

Adv

ST/NB scan
Dual marker

Adv

2 weeks
3 weeks

- B. Eco spin 75mg 100
- B. Folimex gold 100
- B. Dominate forte 1ms x

Review Report

Op. Endogest SR 2000 1ms
X15 da

Adv

Review Report