

Patient Name	Miss. INSHA D/O M	Client Name	Patients Care Clinical Laboratory	Specimen Received	09-Feb-2019
	YOUSUF		Jammu & Kashmir	Specimen Type	Tissue
Age/Sex	16/F	Client Code	MolQ1839P	Collection Date	09-Feb-2019
Patient ID	011902080314	Ref. Doc	OPD(S ABASS CLI LAB)	Report Date	14-Feb-2019
Specimen ID	MOLQ/B-216/19				

SURGICAL PATHOLOGY REPORT

Hemangioma

DIAGNOSIS

HEMANGIOMA

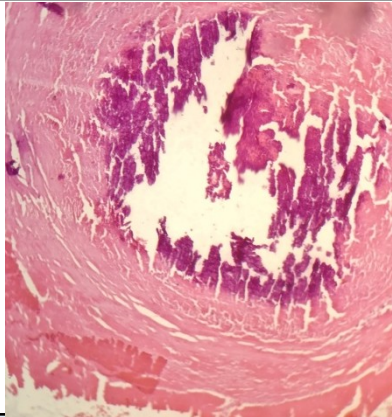

SPECIMEN

Hemangioma

GROSS

received 3x3 cm greyish white tissue piece.

Microscopy

1. Section examined shows fibrocollagenous tissue, blood vessels, muscle bundles and calcifications
2. No malignant cells and no granuloma seen.

Note : All biopsy specimen will be stored for 15 (fifteen) days, block and slides for 5 (five) years only from the time of receipt at the laboratory. No request ,for any of the above will be entertained after the due date.

Reference

- i) Rosai and Ackerman's Surgical Pathology.
- ii) Modern Surgical Pathology.

Gulshan Yadav, MD
Consultant Pathologist