

Patient Name	Mr. RAHUL KUMAR	Client Name	Prakash Hospital, Gurgaon	Specimen Received	08-Feb-2019
Age/Sex	22/M	Client Code	MolQ1672P	Specimen Type	Tissue
Patient ID	011902080211	Ref. Doc		Collection Date	08-Feb-2019
Specimen ID	MOLQ/B-202/19			Report Date	13-Feb-2019

SURGICAL PATHOLOGY REPORT

Glans Penis

DIAGNOSIS

CHRONIC NON-SPECIFIC INFLAMMATION

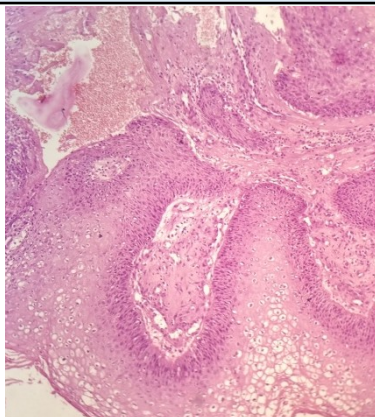

SPECIMEN

Glans Penis

GROSS

Received 1x1cm greyish white tissue piece.

Microscopy

1. Section examined shows squamous epithelial lining with mild atypia involving the lower third cell layer thickness and mild hyperkeratosis with round to oval nucleus.
2. Deeper tissue shows fibro collagenous tissue, blood vessels and inflammatory cells (lymphocytes, polymorphs and plasma cells)
3. No malignant cells and no granuloma seen.

Note : All biopsy specimen will be stored for 15 (fifteen) days, block and slides for 5 (five) years only from the time of receipt at the laboratory. No request ,for any of the above will be entertained after the due date.

Reference

- i) Rosai and Ackerman's Surgical Pathology.
- ii) Modern Surgical Pathology.

Gulshan Yadav, MD
Consultant Pathologist