

Patient Name	Miss. SHAYESTA	Client Name	New Unique Diagnostic Center,	Specimen Received	09-Feb-2019
Age/Sex	14/F		Jammu & Kashmir	Specimen Type	Tissue
Patient ID	011902080376	Client Code	MolQ1833P	Collection Date	09-Feb-2019
Specimen ID	MOLQ/B-217-19	Ref. Doctor	LIFE LINE LAB SUMBAL	Report Date	11-Feb-2019

SURGICAL PATHOLOGY REPORT
HEMORRHOIDS

DIAGNOSIS

HEMORRHOIDS

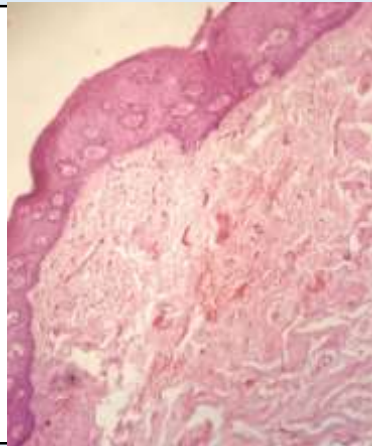

SPECIMEN

Hemorrhoids

GROSS

Received 2x1cm greyish white tissue piece.

Microscopy

1. Section examined shows submucosal glands, fibro collagenous tissue with blood vessels.
2. No granuloma and no malignant cells seen.

Note : All biopsy specimen will be stored for 15 (fifteen)days, block and slides for 5(five) years only from the time of receipt at the laboratory. No request ,for any of the above ,will be entertained after the due date.

Reference

- i) Rosai and Ackerman's Surgical Pathology.
- ii) Modern Surgical Pathology.

Gulshan Yadav, MD
Consultant Pathologist