

Patient Name	Mr. KANHIYA	Client Name	Path Star Diagnostic	Specimen Received	08/02/2019
Age/Sex	27/M	Client Code	MOLQ1098CM	Specimen Type	Tissue
Patient ID	011902080196	Ref. Doc		Collection Date	08/02/2019
Specimen ID	MOLQ/B-205/19			Report Date	11/02/2019

SURGICAL PATHOLOGY REPORT

Phimosis

DIAGNOSIS

NON-SPECIFIC INFLAMMATION



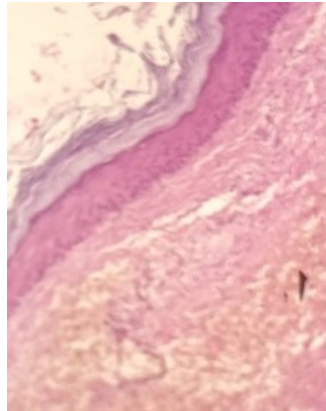

SPECIMEN

Phimosis

GROSS

Received two tissue pieces, 1x1cm each greyish white in color.

Microscopy

1. Section examined shows squamous epithelial lining with round to oval nucleus, mild hyperkeratosis.
2. Deeper tissue shows fibrocollagenous tissue and mononuclear inflammatory cells.
3. No malignant and no granuloma seen.

Note : All biopsy specimen will be stored for 15 (fifteen) days, block and slides for 5 (five) years only from the time of receipt at the laboratory. No request ,for any of the above will be entertained after the due date.

Reference

- i) Rosai and Ackerman's Surgical Pathology.
- ii) Modern Surgical Pathology.

Gulshan Yadav, MD
Consultant Pathologist