

Patient Name	Mr. SUBHASH CHANDRA	Client Name	Lifeaid Wellness Centre	Specimen Received	06/02/2019
Age/Sex	22/M		Gurgaon	Specimen Type	Tissue
Patient ID	011902060399	Client Code	MolQ1476CM	Collection Date	06/02/2019
Specimen ID	MOLQ/B-201/19	Ref. Doc		Report Date	08/02/2019

SURGICAL PATHOLOGY REPORT

Sebaceous cyst

DIAGNOSIS

Infected Sebaceous Cyst.

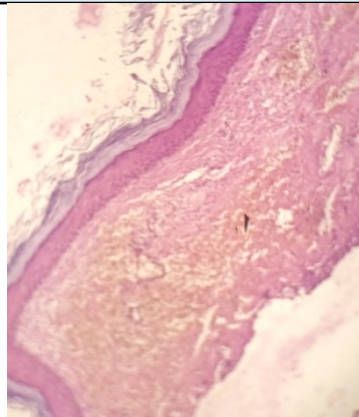

SPECIMEN

Sebaceous cyst

GROSS

Received 2x2 cm greyish white tissue piece.

Microscopy

- Section examined shows Squamous lining epithelial with hyperkeratosis, Parakeratosis, keratin flakes, fibro collagenous tissue, mature adipose cells and inflammatory cells (Lymphocyte, Macrophages).

Note : All biopsy specimen will be stored for 15 (fifteen) days, block and slides for 5 (five) years only from the time of receipt at the laboratory. No request ,for any of the above will be entertained after the due date.

Reference

- Rosai and Ackerman's Surgical Pathology.
- Modern Surgical Pathology.

**Gulshan Yadav, MD
Consultant Pathologist**