

Patient Name	Mrs. RIM JHIM	Client Name	Nisha Diagnostic Centre	Specimen Received	06/02/2019
Age/Sex	28/F		Tauru	Specimen Type	Tissue
Patient ID	011902060227	Client Code	MolQ1588P	Collection Date	06/02/2019
Specimen ID	MOLQ/B-200/19	Ref. Doc	Dr. MANJU YADAV	Report Date	08/02/2019

SURGICAL PATHOLOGY REPORT

Omentum and ovary

DIAGNOSIS

(A) Omentum unremarkable.

(B) Haemorrhagic cyst.

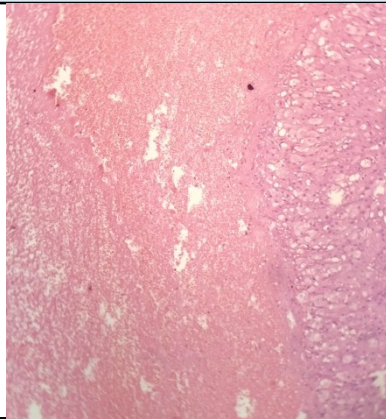

SPECIMEN

Omentum and ovary

GROSS

Received two tissue piece measuring 3x2,2.5x2cm .

Microscopy

(A)Omentum: Section examined shows fibro collagenous tissue, blood vessels. No granuloma and no malignant cells seen.

(B) Ovary: Section examined shows ovarian tissue blood vessels. No granuloma and no malignant cells seen.

Note : All biopsy specimen will be stored for 15 (fifteen) days, block and slides for 5 (five) years only from the time of receipt at the laboratory. No request ,for any of the above will be entertained after the due date.

Reference

- i) Rosai and Ackerman's Surgical Pathology.
- ii) Modern Surgical Pathology.

A handwritten signature in black ink, appearing to read 'Gulshan', written over a light blue rectangular background.

**Gulshan Yadav, MD
Consultant Pathologist**