

Patient Name Mr. GULL MOHD
Age/Sex 50 YRS/M
Patient ID 011902030187
Specimen ID MOLQ/B-189/19

Client Name Patients Care Clinical
Laboratory, Jammu & Kashmir

Specimen Received 05/02/2019
Specimen Type Tissue
Collection Date 05/02/2019
Report Date 07/02/2019

SURGICAL PATHOLOGY REPORT

Lipoma left scalp

Lipoma

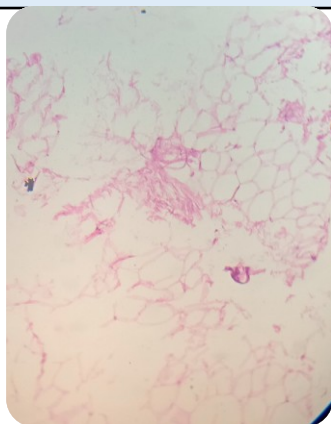

SPECIMEN

Lipoma left scalp

GROSS

Received 7x4cm yellowish tissue piece.

Microscopy

1. Section examined shows mature adipose cells and few inflammatory cells. No granuloma and no malignant cells seen.

Note : All biopsy specimen will be stored for 15 (fifteen) days, block and slides for 5 (five) years only from the time of receipt at the laboratory. No request for any of the above, will be entertained after the due date.

Reference

- i) Rosai and Ackerman's Surgical Pathology.
- ii) Modern Surgical Pathology.



Gulshan Yadav, MD
Consultant Pathologist