

Patient Name	Mr. RAJEEV YADAV	Client Name	Path Star Diagnostic	Specimen Received	01/02/2019
Age/Sex	19 Years/male	Client Code		Specimen Type	Tissue
Patient ID	011902010276			Collection Date	01/02/2019
Specimen ID	MOLQ/B-176/19 (2)			Report Date	04/02/2019

SURGICAL PATHOLOGY REPORT

Varicocelectomy

Left varicocele.

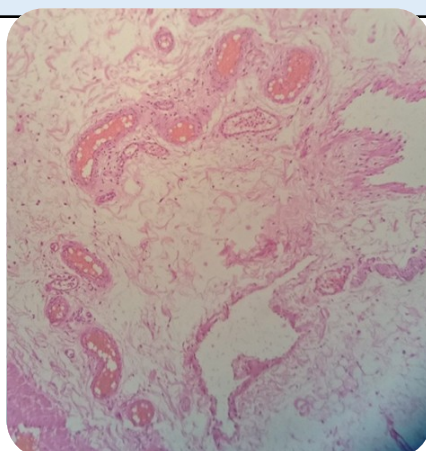

SPECIMEN

Varicocelectomy

GROSS

Received 5x2.1cm greyish white tissue piece

Microscopy

Section examined shows fibrocollagenous tissue and mature adipose cells and large number of blood vessels.

No granuloma and no malignant cells seen.

Note : All biopsy specimen will be stored for 15 (fifteen) days, block and slides for 5 (five) years only from the time of receipt at the laboratory. No request for any of the above, will be entertained after the due date.

Reference

- i) Rosai and Ackerman's Surgical Pathology.
- ii) Modern Surgical Pathology.

Gulshan Yadav, MD
Consultant Pathologist