

<b>Patient Name</b>	Mr. RAJEEV YADAV	<b>Client Name</b>	Path Star Diagnostic	<b>Specimen Received</b>	01/02/2019
<b>Age/Sex</b>	19 Years/male	<b>Client Code</b>		<b>Specimen Type</b>	Tissue
<b>Patient ID</b>	011902010276			<b>Collection Date</b>	01/02/2019
<b>Specimen ID</b>	MOLQ/B-176/19 (2)			<b>Report Date</b>	04/02/2019

## SURGICAL PATHOLOGY REPORT

### Varicocelectomy

#### Left varicocele

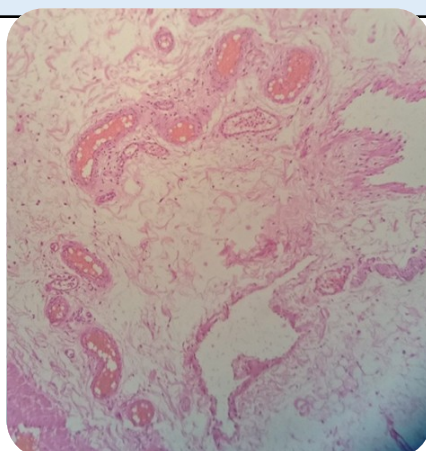

#### **SPECIMEN**

Varicocelectomy

#### **GROSS**

Received 5x2.1cm greyish white tissue piece

#### **Microscopy**

Section examined shows fibro collagenous tissue and mature adipose cells and large number of blood vessels.

No granuloma and no malignant cells seen.

**Note :** All biopsy specimen will be stored for 15 (fifteen) days, block and slides for 5 (five) years only from the time of receipt at the laboratory. No request for any of the above, will be entertained after the due date.

#### **Reference**

- i) Rosai and Ackerman's Surgical Pathology.
- ii) Modern Surgical Pathology.

A handwritten signature in black ink, appearing to read 'Gulshan', written over a light blue rectangular background.

**Gulshan Yadav, MD  
Consultant Pathologist**