

Patient Name	Mr. PARSU RAM	Client Name	Accurate Path (C), Agra	Specimen Received	29/01/2019
Age/Sex	65/M	Client Code		Specimen Type	Tissue
Patient ID	011901290022	Ref. Doctor	DR H V GUPTA)	Collection Date	29/01/2019
Specimen ID	MOLQ/B-158/19			Report Date	02/02/2019

SURGICAL PATHOLOGY REPORT

Penis long staying ulcer

DIAGNOSIS

Balanoposthitis

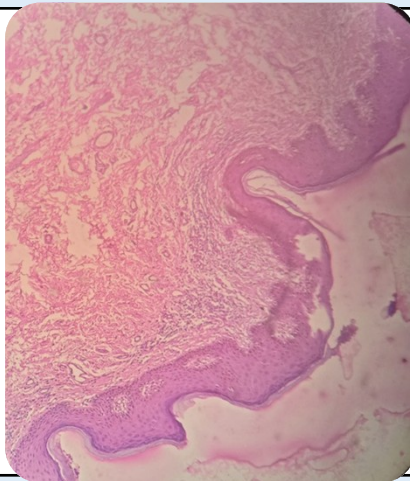

SPECIMEN

Penis long staying ulcer

GROSS

Received 4x2.5cm greyish white tissue piece with skin.

Microscopy

1. Section examined shows Squamous lining epithelial with round nucleus.
2. Deeper tissue shows mononuclear inflammatory cells with fibro collagenous tissue with blood vessels.
3. No granuloma seen.

Note : All biopsy specimen will be stored for 15 (fifteen)days, block and slides for 5(five) years only from the time of receipt at the laboratory. No request ,for any of the above ,will be entertained after the due date.

Reference

- i) Rosai and Ackerman's Surgical Pathology.
- ii) Modern Surgical Pathology.

Gulshan Yadav, MD
Consultant Pathologist