

<b>Patient Name</b>	Mrs. KELA DEVI	<b>Client Name</b>	Komal Ultrasound, Bawal	<b>Specimen Received</b>	29/01/2019
<b>Age/Sex</b>	50/F		Rewari	<b>Specimen Type</b>	Tissue
<b>Patient ID</b>	011901290275	<b>Client Code</b>	MolQ1600P	<b>Collection Date</b>	29/01/2019
<b>Specimen ID</b>	MOLQ/B-163/19	<b>Ref. Doctor</b>		<b>Report Date</b>	01/02/2019

## SURGICAL PATHOLOGY REPORT

### Sebaceous Cyst

#### DIAGNOSIS

**Benign hyperkeratotic lesion**



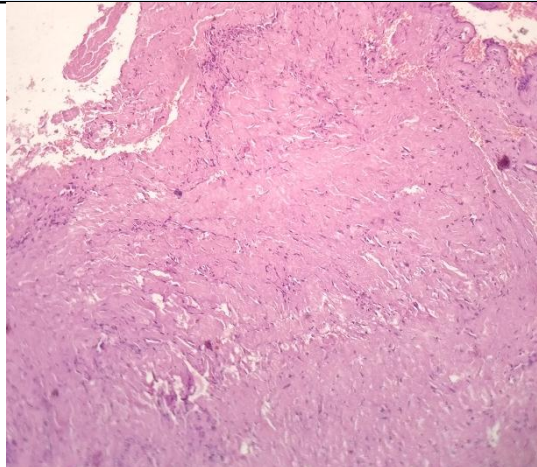

#### SPECIMEN

Sebaceous Cyst

#### GROSS

Received 2x3.2cm cystic tissue piece .

#### Microscopy

- Section examined shows Squamous lining epithelial with small round nucleus with hyperkeratosis and parakeratosis. Deeper tissue shows fibro collagenous tissue .

**Note :** All biopsy specimen will be stored for 15 (fifteen)days, block and slides for 5(five) years only from the time of receipt at the laboratory. No request ,for any of the above ,will be entertained after the due date.

#### Reference

- Rosai and Ackerman's Surgical Pathology.
- Modern Surgical Pathology.

**Gulshan Yadav, MD**  
Consultant Pathologist