

Patient Name	Mr. MUNNU	Client Name	Aravali Hospital	Specimen Received	28/01/2019
Age/Sex	26/M	Client Code	MolQ1899P	Specimen Type	Tissue
Patient ID	011901280067	Ref. Doctor		Collection Date	28/01/2019
Specimen ID	MOLQ/B-153/19			Report Date	31/01/2019

SURGICAL PATHOLOGY REPORT

Lymph under ear lobe

DIAGNOSIS

Keratogenous cyst

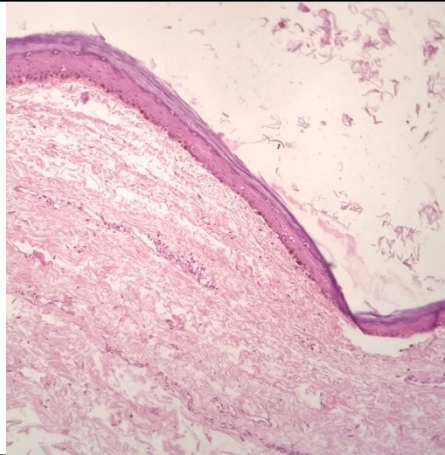

SPECIMEN

Lymph under ear lobe

GROSS

Received autolyzed 2.2x1.3cm greyish white tissue piece.

Microscopy

- Section examined shows Squamous lining epithelial with keratin flakes and fibro collagenous tissue
No granuloma and malignant cells seen.

Note : All biopsy specimen will be stored for 15 (fifteen)days, block and slides for 5(five) years only from the time of receipt at the laboratory. No request ,for any of the above, will be entertained after the due date.

Reference

- Rosai and Ackerman's Surgical Pathology.
- Modern Surgical Pathology.

Gulshan Yadav, MD
Consultant Pathologist