

Patient Name	Mrs. BHAVNA CHIBBER	Client Name	Lifeaid Wellness Centre	Specimen Received	27/01/2019
Age/Sex	42/F		Gurgaon	Specimen Type	Tissue
Patient ID	011901270018	Client Code	MolQ1476CM	Collection Date	27/01/2019
Specimen ID	MOLQ/B-140/19	Ref. Doctor		Report Date	30/01/2019

SURGICAL PATHOLOGY REPORT
HEMORRHOIDS

DIAGNOSIS

HEMORRHOIDS

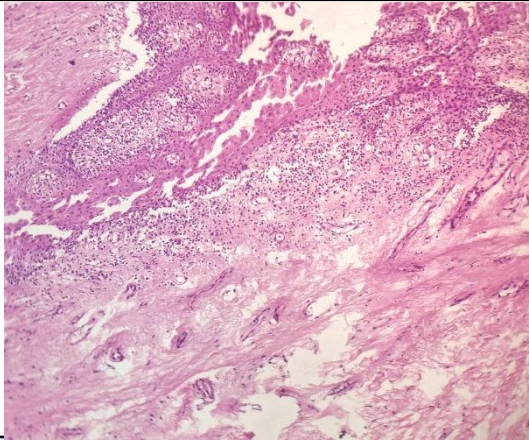

SPECIMEN
Hemorrhoids

GROSS
Received 1x1cm greyish white tissue piece.

Microscopy

1. Section examine shows squamous lining epithelium having round nucleus deeper tissue shows fibro collagenous tissue and large number of blood vessels.
2. No granuloma and no malignant cells seen.

Note : All biopsy specimen will be stored for 15 (fifteen)days, block and slides for 5(five) years only from the time of receipt at the laboratory. No request ,for any of the above ,will be entertained after the due date.

Reference

- i) Rosai and Ackerman's Surgical Pathology.
- ii) Modern Surgical Pathology.

Gulshan Yadav, MD
Consultant Pathologist