

Patient Name	Mrs. MEENA	Client Name	Brijanand Path Lab	Specimen Received	26/01/2019
Age/Sex	26 Years/Female	Client Code	MOLQ1133CM	Specimen Type	Tissue
Patient ID	011901260051	Ref. Doctor		Collection Date	26/01/2019
Specimen ID	MOLQ/B-136/19			Report Date	29/01/2019

SURGICAL PATHOLOGY REPORT

Right Ruptured Ectopic Pregnancy

DIAGNOSIS

Tubal Ectopic Pregnancy

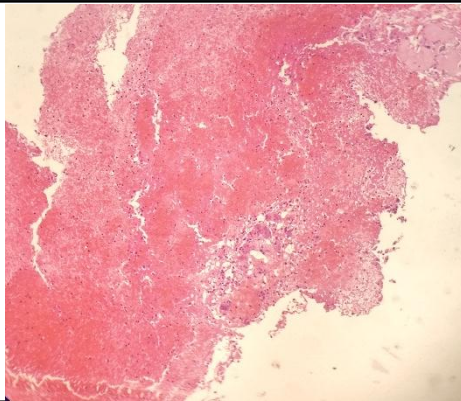

SPECIMEN

Right Ruptured Ectopic Pregnancy

GROSS

Received 9x2.8cm long tube. Cut section shows blood clot.

Microscopy

1. Section examined shows tubal lining epithelium with blood clot.
2. No trophoblastic cells.

Note : All biopsy specimen will be stored for 15 (fifteen)days, block and slides for 5(five) years only from the time of receipt at the laboratory. No request ,for any of the above ,will be entertained after the due date.

Reference

- i) Rosai and Ackerman's Surgical Pathology.
- ii) Modern Surgical Pathology.

Gulshan Yadav, MD
Consultant Pathologist