

Patient Name	Mrs. IMRATI	Client Name	Civil Hospital-P, Gurgaon	Specimen Received	23/01/2019
Age/Sex	19/F	Client Code	MolQ1681P	Specimen Type	Tissue
Patient ID	011901230039	Ref. Doctor		Collection Date	23/01/2019
Specimen ID	MOLQ/B-128/19			Report Date	25/01/2019

SURGICAL PATHOLOGY REPORT

Fibroadenoma for right breast.

DIAGNOSIS

FIBROADENOMA

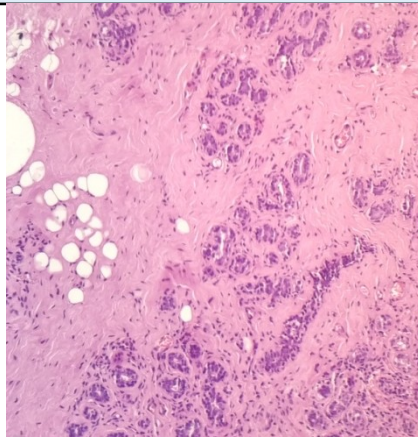

SPECIMEN

Fibroadenoma for right breast.

GROSS

Received 4.2x2.8 cm greyish white tissue piece.

Microscopy

1. Section examined shows cystically dilated ducts with cuboidal epithelium with small round nucleus surrounded by fibro collagenous tissue.
2. No granuloma seen.
3. No malignant cells seen.

Note : All biopsy specimen will be stored for 15 (fifteen)days, block and slides for 5(five) years only from the time of receipt at the laboratory. No request ,for any of the above ,will be entertained after the due date.

Reference

- i) Rosai and Ackerman's Surgical Pathology.
- ii) Modern Surgical Pathology.

Gulshan Yadav, MD
Consultant Pathologist