

Patient Name	Mrs. DEEPIKA SHARMA	Client Name	Polaris Hospital,	Specimen Received	18/01/2019
Age/Sex	31 Years/Female		Gurgaon	Specimen Type	Tissue
Patient ID	011901180299	Client Code		Collection Date	18/01/2019
Specimen ID	MOLQ/B-95/19	Ref. Doctor		Report Date	24/01/2019

SURGICAL PATHOLOGY REPORT

Right Ankle Tumor

DIAGNOSIS

PIGMENTED VILLONODULAR SYNOVITIS

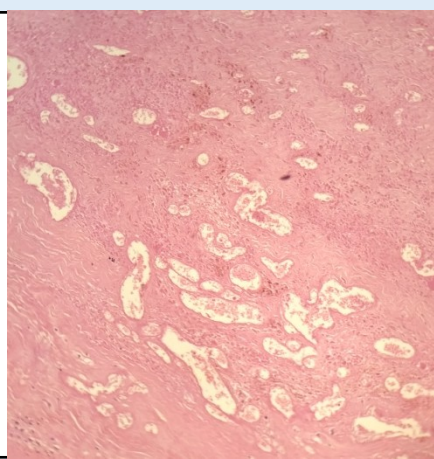

SPECIMEN

Right Ankle Tumor

GROSS

Received 1x1 cm greyish white tissue piece.

Microscopy

- Section examined shows fibrocollagenous tissues with few inflammatory cells (lymphocytes, histiocytes) and melanin pigmentation
- No granuloma and no malignant cells seen.

Note : All biopsy specimen will be stored for 15 (fifteen)days, block and slides for 5(five) years only from the time of receipt at the laboratory. No request ,for any of the above ,will be entertained after the due date.

Reference

- Rosai and Ackerman's Surgical Pathology.
- Modern Surgical Pathology.

**Gulshan Yadav, MD
Consultant Pathologist**