

<b>Patient Name</b>	Mrs. DEEPIKA SHARMA	<b>Client Name</b>	Polaris Hospital,	<b>Specimen Received</b>	18/01/2019
<b>Age/Sex</b>	31 Years/Female		Gurgaon	<b>Specimen Type</b>	Tissue
<b>Patient ID</b>	011901180299	<b>Client Code</b>		<b>Collection Date</b>	18/01/2019
<b>Specimen ID</b>	MOLQ/B-95/19	<b>Ref. Doctor</b>		<b>Report Date</b>	24/01/2019

**SURGICAL PATHOLOGY REPORT**

**Right Ankle Tumor**

**DIAGNOSIS**

**PIGMENTED TENOSYNOVITIS**

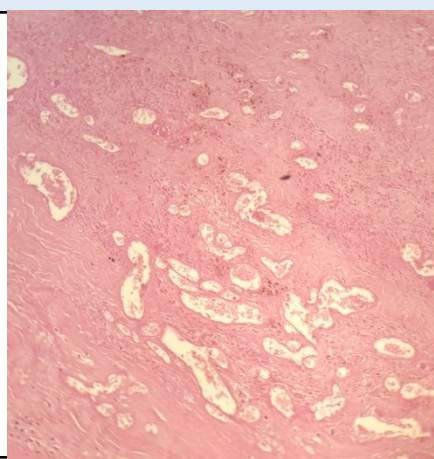

**SPECIMEN**

Right Ankle Tumor

**GROSS**

Received 1x1 cm greyish white tissue piece.

**Microscopy**

1. Section examined shows fibrocollagenous tissues with few inflammatory cells (lymphocytes, histiocytes) and melanin pigmentation
2. No granuloma and no malignant cells seen.

**Note :** All biopsy specimen will be stored for 15 (fifteen)days, block and slides for 5(five) years only from the time of receipt at the laboratory. No request ,for any of the above ,will be entertained after the due date.

**Reference**

- i) Rosai and Ackerman's Surgical Pathology.
- ii) Modern Surgical Pathology.

A handwritten signature in black ink, appearing to read 'Gulshan', written over a light blue rectangular background.

**Gulshan Yadav, MD  
Consultant Pathologist**