

Patient Name	Mrs. FARZANA	Client Name	New Unique Diagnostic Centre	Specimen Received	16/01/2019
Age/Sex	50 Years/Female		Jammu & Kashmir	Specimen Type	Tissue
Patient ID	011901160439	Client Code	MolQ1833P	Collection Date	16/01/2019
Specimen ID	MOLQ/B-90/19	Ref. Doc	DR.ISHFAQ)	Report Date	19/01/2019

SURGICAL PATHOLOGY REPORT

GALL BLADDER.

DIAGNOSIS

CHOLECYSTITIS AND CHOLELITHIASIS.

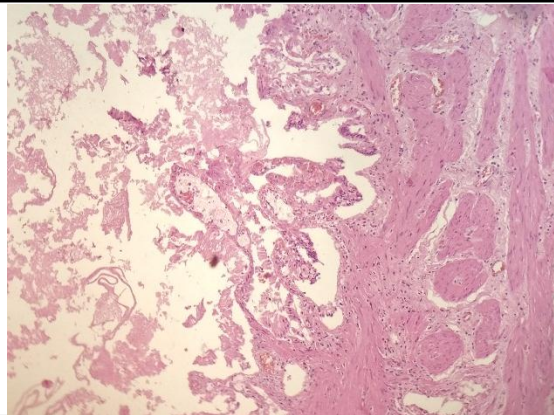

SPECIMEN

Gall Bladder.

GROSS

Received 6.2x2.8cm long gall bladder.

Microscopy

1. Section examined shows ulcerative mucosa and Rokitansky-Aschoff sinuses with fibrocollagenous tissue and inflammatory cells.

Note : All biopsy specimen will be stored for 15 (fifteen) days, block and slides for 5 (five) years only from the time of receipt at the laboratory. No request for any of the above will be entertained after the due date.

Reference

- i) Rosai and Ackerman's Surgical Pathology.
- ii) Modern Surgical Pathology.

**Gulshan Yadav, MD
Consultant Pathologist**