

Patient Name	Mrs. MRIDULA BEHL	Client Name	Lifeaid Wellness Centre	Specimen Received	16/01/2019
Age/Sex	34 Years/Female		Gurgaon	Specimen Type	Tissue
Patient ID	011901160132	Client Code	MolQ1476CM	Collection Date	16/01/2019
Specimen ID	MOLQ/B-82/19	Ref. Doctor		Report Date	18/01/2019

SURGICAL PATHOLOGY REPORT

Mucosal tag from anal canal (Mucosa).

DIAGNOSIS

SKIN TAG.

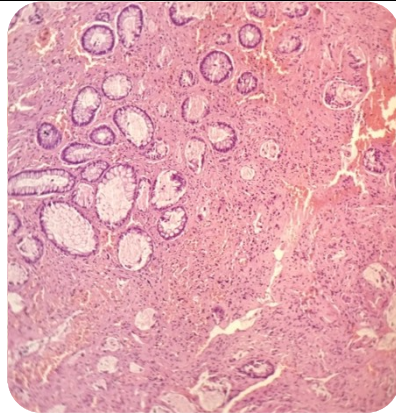

SPECIMEN

Mucosal tag from anal canal (Mucosa).

GROSS

Received two greyish white tissue piece measuring 1x1cm .

Microscopy

- Section examined shows Squamous lining epithelial with sub mucosal glands, fibro collagenous tissue, blood vessels and inflammatory cells.
- No malignant cells and no granuloma seen.

Note : All biopsy specimen will be stored for 15 (fifteen)days, block and slides for 5(five) years only from the time of receipt at the laboratory. No request ,for any of the above ,will be entertained after the due date.

Reference

- Rosai and Ackerman's Surgical Pathology.
- Modern Surgical Pathology.

Gulshan Yadav, MD
Consultant Pathologist