

Patient Name	Mr. SANJAY GOYAL	Client Name	Goyal Ultrasound & Diagnostic Center, Gurgaon	Specimen Received	14/01/2019
Age/Sex	48 Years/Male	Client Code	MolQ1664P	Specimen Type	Tissue
Patient ID	011901140235	Ref. Doctor		Collection Date	14/01/2019
Specimen ID	MOLQ/B-75/19			Report Date	16/01/2019

SURGICAL PATHOLOGY REPORT

GALL BLADDER.

DIAGNOSIS

CHOLECYSTITIS AND CHOLELITHIASIS.

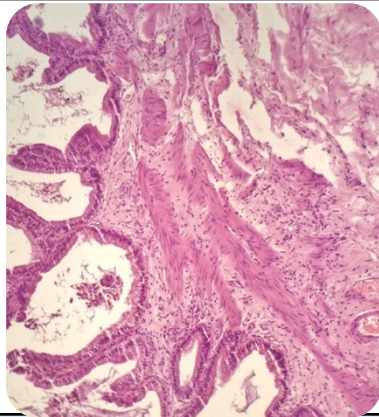

SPECIMEN

Gall Bladder.

GROSS

Received 6.5x3.2cm long gall bladder. Cut section shows stone.

Microscopy

1. Section examined shows ulcerative mucosa and Rokitansky-Aschoff sinuses with fibrocollagenous tissue and inflammatory cells.

Note : All biopsy specimen will be stored for 15 (fifteen) days, block and slides for 5 (five) years only from the time of receipt at the laboratory. No request, for any of the above, will be entertained after the due date.

Reference

- i) Rosai and Ackerman's Surgical Pathology.
- ii) Modern Surgical Pathology.

Gulshan Yadav, MD
Consultant Pathologist