

Patient Name	Mr. RAM RISHIPAL	Client Name	S. S. Polyclinic	Specimen Received	09-Jan-2019
Age/Sex	40/Male		New Delhi	Specimen Type	Tissue
Patient ID	011901090159	Client Code	MolQ1335CM	Collection Date	09-Jan-2019
Specimen ID	MOLQ/B-47/19	Ref. Doctor		Report Date	17-Jan-2019

SURGICAL PATHOLOGY REPORT

Eyelid Cyst

DIAGNOSIS

DERMAL NEVUS WITH MILD ATYPIA



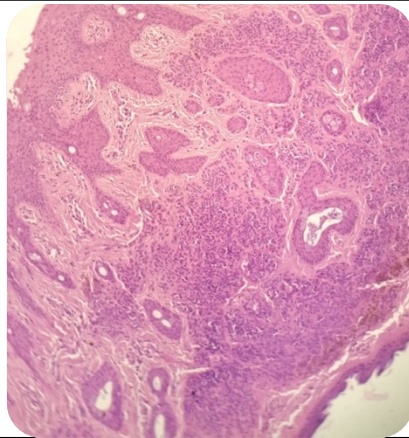

SPECIMEN

Eyelid Cyst

GROSSING

Received 0.5 x 0.5 cm greyish white tissue piece.

Microscopy

1. Section examined shows presence of nests of round to oval cells in superficial dermis.
2. Pigmented cells with well defined cell boundaries are seen at the periphery. Cells have abundant eosinophilic to amphophilic cytoplasm with uniform nuclear chromatin.
3. Mild atypia with angulated junctional activity is not seen.
4. Mitosis is minimal.

Note : All biopsy specimen will be stored for 15 (fifteen) days, block and slides for 5 (five) years only from the time of receipt at the laboratory. No request for any of the above will be entertained after the due date.

Reference

- i) Rosai and Ackerman's Surgical Pathology.
- ii) Modern Surgical Pathology

Gulshan Yadav, MD
Consultant Pathologist