

Patient Name	Mrs. MANTOR	Client Name	Civil Hospital-P	Specimen Received	12/01/2019
Age/Sex	20 Years/Female		Gurgaon	Specimen Type	Tissue
Patient ID	011901120038	Client Code	MolQ1681P	Collection Date	12/01/2019
Specimen ID	MOLQ/B-63/19	Ref. Doctor	DR SAURABH BESWAL	Report Date	14/01/2019

SURGICAL PATHOLOGY REPORT

Right breast lump

DIAGNOSIS

BENIGN BREAST LESION

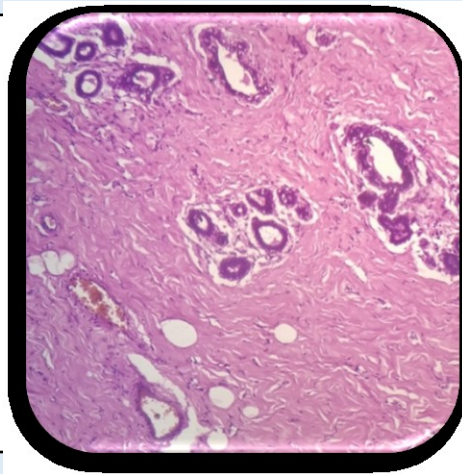

SPECIMEN

Right breast lump

GROSS

Received 4x3.5cm greyish white tissue piece well encapsulated .

Microscopy

1. Section examined ducts lined by cuboidal lining epithelium, few ducts are dilated surrounded by fibrocollagenous tissue.
2. No malignant cells and no granuloma seen.

Note : All biopsy specimen will be stored for 15 (fifteen)days, block and slides for 5(five) years only from the time of receipt at the laboratory. No request ,for any of the above ,will be entertained after the due date.

Reference

- i) Rosai and Ackerman's Surgical Pathology.
- ii) Modern Surgical Pathology.

Gulshan Yadav, MD
Consultant Pathologist