

Patient Name	Mr. SARTAJ AJ 731	Client Name	Patients Care Clinical Laboratory,	Specimen Received	10/01/2019
Age/Sex	32 Years/Male		Jammu & Kashmir	Specimen Type	Tissue
Patient ID	011901100214	Client Code	MolQ1839P	Collection Date	10/01/2019
Specimen ID	MOLQ/B-58/19	Ref. Doctor		Report Date	14/01/2019

SURGICAL PATHOLOGY REPORT

Fistula

DIAGNOSIS

Non specific inflammation.

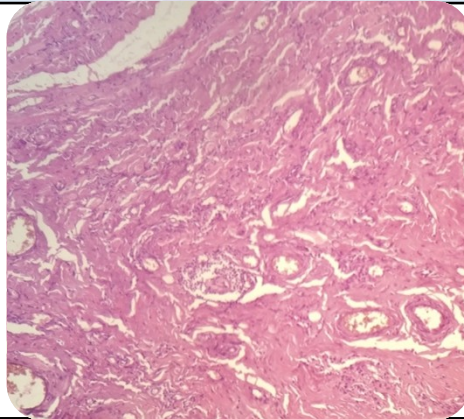

SPECIMEN

Fistula

GROSS

Received 3x2cm greyish white tissue piece.

Microscopy

- Section examined shows Squamous epithelial cells with under lining (muscle bundles, fibro collagenous cells ,blood vessels and inflammatory cells).

Note : All biopsy specimen will be stored for 15 (fifteen)days, block and slides for 5(five) years only from the time of receipt at the laboratory. No request ,for any of the above ,will be entertained after the due date.

Reference

- Rosai and Ackerman's Surgical Pathology.
- Modern Surgical Pathology.

Gulshan Yadav, MD
Consultant Pathologist