

Patient Name	Mrs. SANGEETA YADAV	Client Name	Yadav Lab-B	Specimen Received	10/01/2019
Age/Sex	48/F		Alwar	Specimen Type	Tissue
Patient ID	011901100139	Client Code	MOLQ1095CM	Collection Date	10/01/2019
Specimen ID	MOLQ/B-54/19	Ref. Doctor	DR SUNIL KUMAR YADAV	Report Date	12/01/2019

SURGICAL PATHOLOGY REPORT

Uterus

DIAGNOSIS

LEIOMYOMA

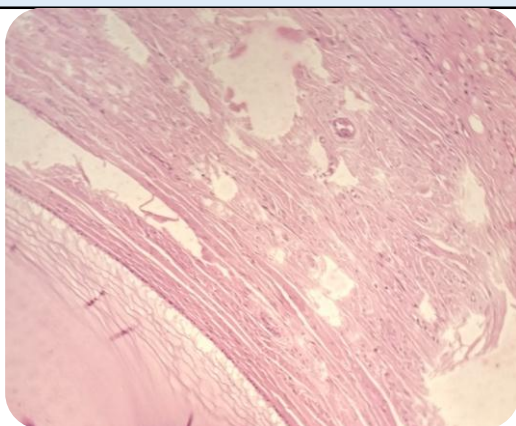

SPECIMEN

Uterus

GROSS

Received 11.5x5.2cm long uterus with cervix with 5x5.2cm fibroid and endometrium thickness 0.5mm .

Microscopy

Section examined shows

1. Endometrium with proliferative phase.
2. Myometrium with muscle bundles.
3. Cervix with mono nuclear inflammatory cells.
4. Fibroid with inter lacing muscle bundles.

Note : All biopsy specimen will be stored for 15 (fifteen)days, block and slides for 5(five) years only from the time of receipt at the laboratory. No request ,for any of the above ,will be entertained after the due date.

Reference

- i) Rosai and Ackerman's Surgical Pathology.
- ii) Modern Surgical Pathology.

Gulshan Yadav, MD
Consultant Pathologist