

Patient Name	SAURABH AGGARWAL	Client Name	SKD Memorials Sahara Hospital	Specimen Received	09/01/2019
Age/Sex	28/F			Specimen Type	Tissue
Patient ID	011901090163	Client Code		Collection Date	09/01/2019
Specimen ID	MOLQ/B-48/19	Ref. Doctor		Report Date	12/01/2019

SURGICAL PATHOLOGY REPORT

Gall bladder

DIAGNOSIS

CHOLECYSTITIS AND CHOLELITHIASIS

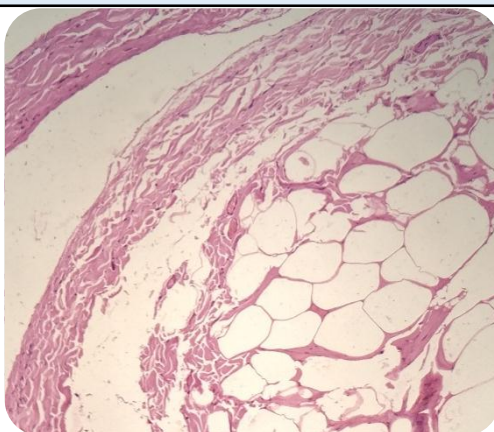

SPECIMEN

Gall bladder

GROSS

Received 6.1x3.2cm long gall bladder cut section shows stone .

Microscopy

1. Section examined shows ulcerative mucosa and Rokitansky Aschoff sinus with fibrocollagenous tissue and inflammatory cells .

Note : All biopsy specimen will be stored for 15 (fifteen) days, block and slides for 5 (five) years only from the time of receipt at the laboratory. No request ,for any of the above ,will be entertained after the due date.

Reference

- i) Rosai and Ackerman's Surgical Pathology.
- ii) Modern Surgical Pathology.

Gulshan Yadav, MD
Consultant Pathologist