

Patient Name	Mr. S P SHARMA-22828	Client Name	Pushpanjali Hospital (Rewari),	Specimen Received	10/01/2019
Age/Sex	76 Years/Male	Client Code	MolQ1789CM	Specimen Type	Tissue
Patient ID	011901100230	Ref. Doc	DR.S P YADAV	Collection Date	10/01/2019
Specimen ID	MOLQ/B-55/19			Report Date	12/01/2019

SURGICAL PATHOLOGY REPORT

Truecut Prostrate

DIAGNOSIS

PROSTATIC ADENOCARCINOMA. GLEASONS SCORE 6

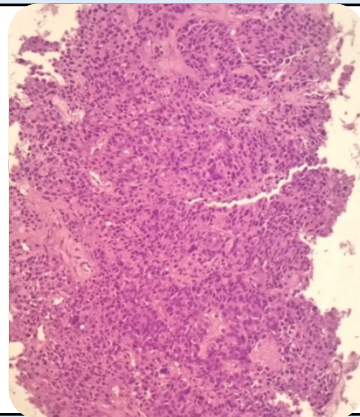

SPECIMEN

Truecut Prostrate

GROSS

Received six greyish white tissue piece measuring 1x0.1 cm each in a single container.

Microscopy

Histologic Type

Adenocarcinoma

Histologic Grade

Gleason Pattern

Primary (Predominant) Pattern

Grade 4

Secondary Pattern

Grade 2

Total Gleason Score: 6

Note : All biopsy specimen will be stored for 15 (fifteen) days, block and slides for 5 (five) years only from the time of receipt at the laboratory. No request ,for any of the above will be entertained after the due date.

Periprostatic Fat Invasion:

Not identified

Seminal Vesicle Invasion:

Not identified

Lymph-Vascular Invasion

Not present

Perineural Invasion

Not present.

Reference

- i) Rosai and Ackerman's Surgical Pathology.
- ii) Modern Surgical Pathology.

Gulshan Yadav, MD
Consultant Pathologist