

Patient Name	Mrs. OMAL	Client Name	Star Path Lab,	Specimen Received	09/01/2019
Age/Sex	50/F		Jamalpur	Specimen Type	Tissue
Patient ID	011901090209	Client Code	MolQ1652P	Collection Date	09/01/2019
Specimen ID	MOLQ/B-50/19	Ref. Doctor		Report Date	11/01/2019

SURGICAL PATHOLOGY REPORT

Uterus

DIAGNOSIS

LEIOMYOMA

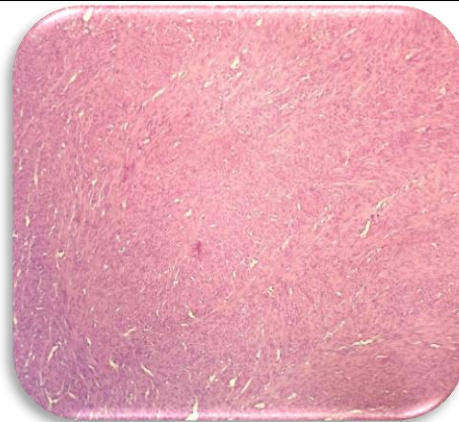

SPECIMEN

Uterus

GROSS

Received 12x4.2cm long uterus with cervix with bilateral adnexa. Ovary measuring 3x2,2x2cm cut section shows 6x5cm fibroid.

Microscopy

Section examined shows

Endometrium with proliferative phase.

Myometrium with muscle bundle .

Cervix mononuclear inflammatory cells.

Fibroid with inter lacing muscle bundle.

Ovary haemorrhagic cyst and tube unremarkable.

Other ovary and tube unremarkable.

Note : All biopsy specimen will be stored for 15 (fifteen)days, block and slides for 5(five) years only from the time of receipt at the laboratory. No request ,for any of the above ,will be entertained after the due date.

Reference

- i) Rosai and Ackerman's Surgical Pathology.
- ii) Modern Surgical Pathology.

Gulshan Yadav, MD
Consultant Pathologist