

Patient Name	Mrs. RACHNA	Client Name	Path Star Diagnostic.	Specimen Received	09/01/2019
Age/Sex	41/F		Delhi	Specimen Type	Tissue
Patient ID	011901090113	Client Code	MOLQ1098CM	Collection Date	09/01/2019
Specimen ID	MOLQ/B-46/19	Ref. Doctor		Report Date	11/01/2019

SURGICAL PATHOLOGY REPORT

Pyosalpinx

DIAGNOSIS

PYOSALPINX

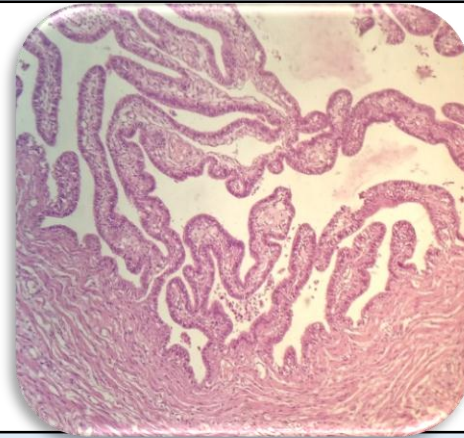

SPECIMEN

Pyosalpinx

GROSS

Received two greyish white tissue piece measuring 4x1.0, 2x1.1cm .

Microscopy

1. Section examined shows tubal lining epithelium with surrounding tissue, polymorphs, lymphocyte with pus cells
2. No malignant cells and no granuloma seen.

Note : All biopsy specimen will be stored for 15 (fifteen) days, block and slides for 5 (five) years only from the time of receipt at the laboratory. No request, for any of the above, will be entertained after the due date.

Reference

- i) Rosai and Ackerman's Surgical Pathology.
- ii) Modern Surgical Pathology.

Gulshan Yadav, MD
Consultant Pathologist