

Patient Name	Mr. ILYAS AH WAN	Client Name	Patients Care Clinical	Specimen Received	05/01/2019
	7268		Laboratory, Jammu & Kashmir	Specimen Type	Tissue
Age/Sex	25/M	Client Code	MolQ1839P	Collection Date	07/01/2019
Patient ID	011901050257	Ref. Doctor	OPD / LIFE CARE DOORU	Report Date	10/01/2019
Specimen ID	MOLQ/B-39/19				

SURGICAL PATHOLOGY REPORT

SEBACEOUS CYST.

DIAGNOSIS

SEBACEOUS CYST.

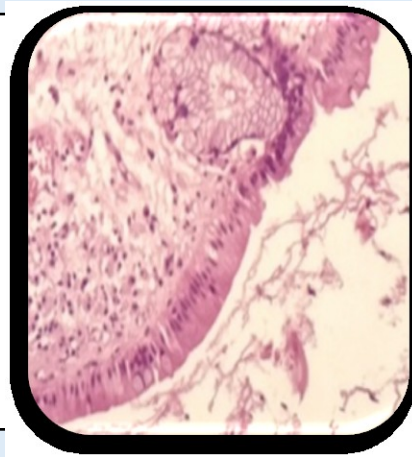

SPECIMEN

Sebaceous cyst

GROSS

Received 3x3.1cm cystic tissue piece.

Microscopy

- Section examined shows keratin flakes mature adipose tissue, fibro collagenous tissue.
No malignant and no granuloma seen.

Note : All biopsy specimen will be stored for 15 (fifteen)days, block and slides for 5(five) years only from the time of receipt at the laboratory. No request ,for any of the above ,will be entertained after the due date.

Reference

- Rosai and Ackerman's Surgical Pathology.
- Modern Surgical Pathology.

Gulshan Yadav, MD
Consultant Pathologist