<b>Patient Name</b>	<b>Mr. SURJEET</b>	<b>Client Name</b>	Asian Diagnostic Centre	<b>Specimen Received</b>	04/01/2019
<b>Age/Sex</b>	24 Years/Male	<b>Client Code</b>	MolQ1300CW	<b>Specimen Type</b>	Tissue
<b>Patient ID</b>	011901040228			<b>Collection Date</b>	04/01/2019
<b>Specimen ID</b>	MOLQ/B-23/19			<b>Report Date</b>	07/01/2019

## SURGICAL PATHOLOGY REPORT

### Pilonidal Sinus

#### NON-SPECIFIC INFLAMMATION



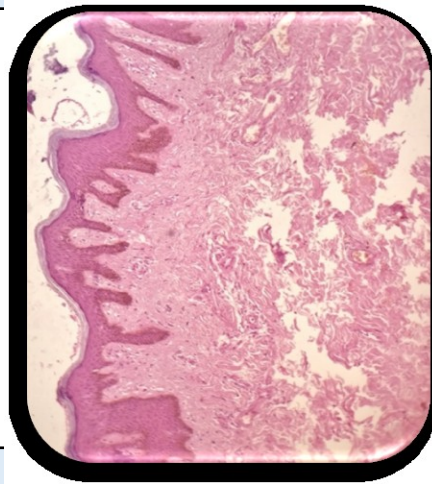

#### SPECIMEN

Pilonidal Sinus

#### GROSS

Received 3x2.5cm tissue piece with skin and track.

#### Microscopy

1. Section examined shows Squamous lining epithelium with round to oval nucleus. Deeper tissue shows fibro collagenous tissue blood vessels, mature adipose cells and inflammatory cells.
2. No malignant and no granuloma seen.

**Note :** All biopsy specimen will be stored for 15 (fifteen) days, block and slides for 5 (five) years only from the time of receipt at the laboratory. No request for any of the above, will be entertained after the due date.

#### Reference

- i) Rosai and Ackerman's Surgical Pathology.
- ii) Modern Surgical Pathology.

**Gulshan Yadav, MD**  
Consultant Pathologist