

Patient Name	Mrs. KHUSBOO DEVI	Client Name	Civil Hospital-P	Specimen Received	04/01/2019
Age/Sex	26/F		Gurgaon	Specimen Type	Tissue
Patient ID	011901040153	Client Code	MolQ1681P	Collection Date	04/01/2019
Specimen ID	MOLQ/B-20/19	Ref. Doctor	DR. SAURABH DESWAL	Report Date	07/01/2019

SURGICAL PATHOLOGY REPORT

Perivalvular skin

DIAGNOSIS

SKIN TAG

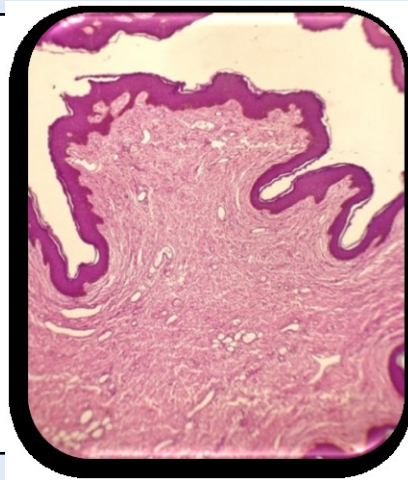

SPECIMEN

Perivalvular skin

GROSSING

Received 4x3cm skin tissue piece.

Microscopy

1. Section examined shows squamous lining epithelium with mild hyperkeratosis with small round nucleus.
2. Deeper tissue shows fibro collagenous tissue and inflammatory cells.
3. No malignant and no granuloma seen.

Note : All biopsy specimen will be stored for 15 (fifteen) days, block and slides for 5 (five) years only from the time of receipt at the laboratory. No request for any of the above will be entertained after the due date.

Reference

- i) Rosai and Ackerman's Surgical Pathology.
- ii) Modern Surgical Pathology

Gulshan Yadav, MD
Consultant Pathologist