

Patient Name	Mrs. IQRA JAN	Client Name	Tantray Labs,	Specimen Received	03/01/2019
Age/Sex	/F		Jammu & Kashmir	Specimen Type	Tissue
Patient ID	011901030280	Client Code	MolQ1849P	Collection Date	03/01/2019
Specimen ID	MOLQ/B-11-19	Ref. Doctor		Report Date	07/01/2019

SURGICAL PATHOLOGY REPORT

Fibroadenoma

DIAGNOSIS

FIBROADENOMA.

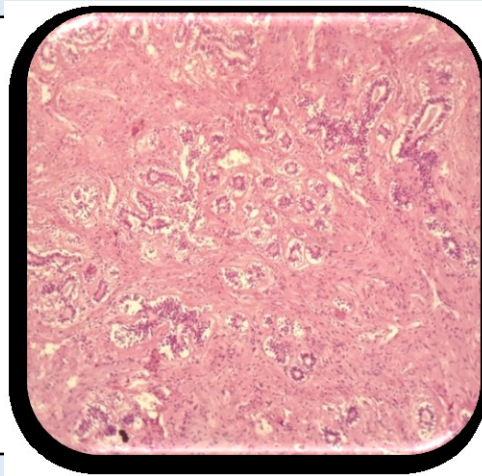

SPECIMEN
FIBROADENOMA

GROSS
Received 4x4.2cm greyish white tissue piece wall encapsulated.

Microscopy

1. Section examined shows cystically dilated ducts with cuboidal epithelium with small round nucleus surrounded by fibro collagenous tissue.
2. No granuloma seen.
3. No malignant cells seen.

Note : All biopsy specimen will be stored for 15 (fifteen)days, block and slides for 5(five) years only from the time of receipt at the laboratory. No request ,for any of the above ,will be entertained after the due date.

Reference

- i) Rosai and Ackerman's Surgical Pathology.
- ii) Modern Surgical Pathology.

Gulshan Yadav, MD
Consultant Pathologist