

Patient Name	Mr. PRIYANSHU	Client Name	Pushpanjali Hospital (Rewari)	Specimen Received	31/12/2018
Age/Sex	15/M	Client Code	MolQ1789CM	Specimen Type	Tissue
Patient ID	011812310148	Ref. Doctor	DR SHYRESH	Collection Date	31/12/2018
Specimen ID	MOLQ/B-1530-18			Report Date	05/01/2019

SURGICAL PATHOLOGY REPORT

Distal Aspect of Tibia Bone

DIAGNOSIS

ANEURYSMAL BONE CYST

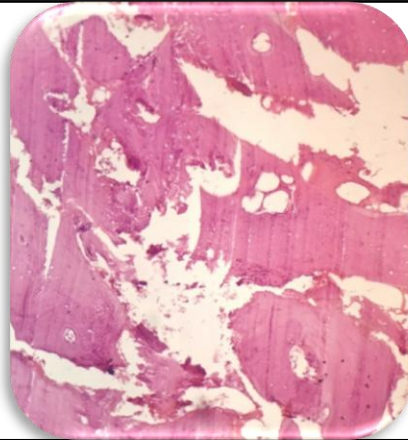

SPECIMEN

Distal Aspect of Tibia Bone

GROSSING

Received multiple greyish white tissue piece.

Microscopy

1. Section examined shows bony trabeculae with osteoblasts and RBCs.
2. No malignant cells and no granuloma seen.

Note : All biopsy specimen will be stored for 15 (fifteen) days, block and slides for 5 (five) years only from the time of receipt at the laboratory. No request for any of the above will be entertained after the due date.

Reference

- i) Rosai and Ackerman's Surgical Pathology.
- ii) Modern Surgical Pathology

Gulshan Yadav, MD
Consultant Pathologist