

Patient Name	Mrs. PRIYANKA-22365	Client Name	Pushpanjali Hospital (Rewari)	Specimen Received	29/12/2018
Age/Sex	25 YRS/F	Client Code	MolQ1789CM	Specimen Type	Tissue
Patient ID	011812290165	Ref. Doctor	DR.KIRAN	Collection Date	29/12/2018
Specimen ID	MOLQ/B-1511/18-2			Report Date	05/01/2019

SURGICAL PATHOLOGY REPORT

Right Tube

DIAGNOSIS

TUBE CONFIRMED AND UNREMARKABLE

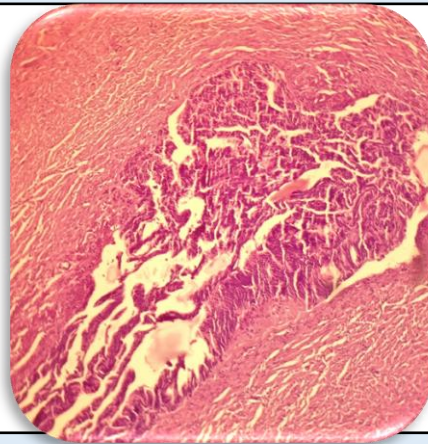

SPECIMEN

Right Tube

GROSS

Received 1x1cm greyish white tissue piece.

Microscopy

1. Fallopion Tube confirmed and Unremarkable

Note : All biopsy specimen will be stored for 15 (fifteen)days, block and slides for 5(five) years only from the time of receipt at the laboratory. No request ,for any of the above, will be entertained after the due date.

Reference

- i) Rosai and Ackerman's Surgical Pathology.
- ii) Modern Surgical Pathology.

A handwritten signature in black ink, appearing to read 'Gulshan'.

Gulshan Yadav, MD
Consultant Pathologist