

Patient Name	Mrs. REKHA	Client Name	MolQ Collection Center,	Specimen Received	31/12/2018
Age/Sex	32 Years/Female		Vivekananda Arogya Kendra	Specimen Type	Tissue
Patient ID	051812310007	Client Code	MolQ1815CC	Collection Date	31/12/2018
Specimen ID	MOLQ/B-1524/18	Ref. Doctor		Report Date	04/01/2019

SURGICAL PATHOLOGY REPORT

Bilateral Accessory Breast Tissue

DIAGNOSIS

BILATERAL ACCESSORY BREAST TISSUE



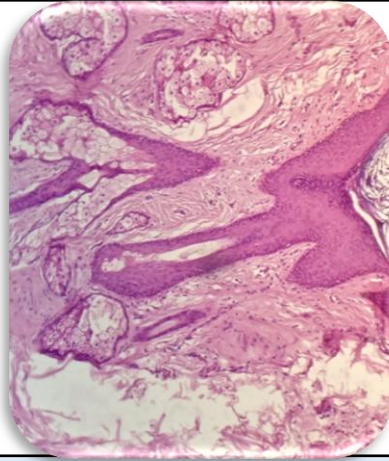

SPECIMEN

Bilateral Accessory Breast Tissue

GROSS

Container 1 (Right): Received 8x5x5 cm yellowish tissue piece with skin.

Container 2 (Left): Received 9x5x4.1 cm yellowish

Microscopy

1. Right: Section examined shows squamous epithelial lining, deeper tissue shows ducts lined by cuboidal lining epithelium and hair follicle, sebaceous glands and inflammatory cells. No malignant cells and no granuloma seen.
1. Left: Section examined shows squamous epithelial lining, deeper tissue shows ducts lined by cuboidal lining epithelium and hair follicle, sebaceous glands, inflammatory cells and mature adipose cells. No malignant cells and no granuloma seen.

Note : All biopsy specimen will be stored for 15 (fifteen) days, block and slides for 5 (five) years only from the time of receipt at the laboratory. No request, for any of the above, will be entertained after the due date.

Reference

- i) Rosai and Ackerman's Surgical Pathology.
- ii) Modern Surgical Pathology.

Gulshan Yadav, MD
Consultant Pathologist