

Patient Name	Mr. NARENDER SHARMA-22767	Client Name	Pushpanjali Hospital (Rewari)	Specimen Received	01/01/2019
Age/Sex	31 Years/Male	Client Code	MolQ1789CM	Specimen Type	Tissue
Patient ID	011901010167	Ref. Doctor	DR SP YADAV	Collection Date	01/01/2019
Specimen ID	MOLQ/B-07/19			Report Date	04/01/2019

SURGICAL PATHOLOGY REPORT

APPENDIX.

DIAGNOSIS

ACUTE APPENDICITIS.

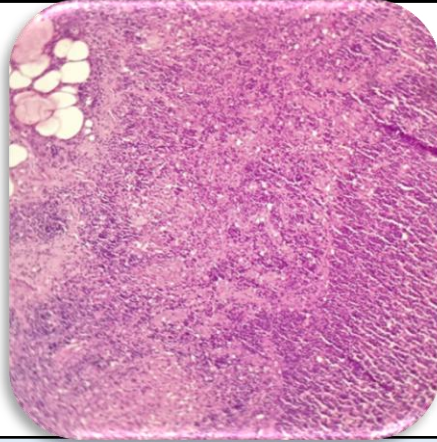

SPECIMEN

Appendix.

GROSS

Received 4x2 cm long appendix. Cut section shows fecolith

Microscopy

1. Section examined shows lymphoid follicles with ulcerative mucosa.
2. Deeper tissue shows inflammatory cells.

Note : All biopsy specimen will be stored for 15 (fifteen) days, block and slides for 5 (five) years only from the time of receipt at the laboratory. No request, for any of the above, will be entertained after the due date.

Reference

- i) Rosai and Ackerman's Surgical Pathology.
- ii) Modern Surgical Pathology.

**Gulshan Yadav, MD
Consultant Pathologist**