

Patient Name	Mrs. GUDIYA	Client Name	Civil Hospital-P	Specimen Received	01/01/2019
Age/Sex	24 Years/Female		Gurgaon	Specimen Type	Tissue
Patient ID	011901010104	Client Code	MolQ1681P	Collection Date	01/01/2019
Specimen ID	MOLQ/B-04/18	Ref. Doctor	DR AMANDEEP SINGH	Report Date	04/01/2019

SURGICAL PATHOLOGY REPORT

Left breast lump

DIAGNOSIS

BENIGN BREAST LESION WITH CHRONIC INFLAMMATION.

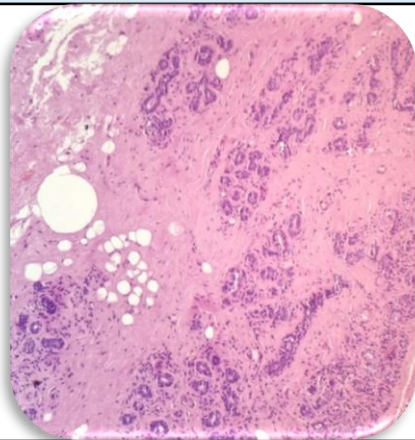

SPECIMEN

Left breast lump

GROSS

Received 3x3cm greyish white tissue piece

Microscopy

1. Section examined shows large number of ducts lined by cuboidal lining epithelial surrounded by fibro collagenous tissue with mono nuclear inflammatory cells
2. No malignant and no granuloma seen.

Note : All biopsy specimen will be stored for 15 (fifteen)days, block and slides for 5(five) years only from the time of receipt at the laboratory. No request ,for any of the above ,will be entertained after the due date.

Reference

- i) Rosai and Ackerman's Surgical Pathology.
- ii) Modern Surgical Pathology.

Gulshan Yadav, MD
Consultant Pathologist