

Patient Name	Mr. PITAMBAR THWA	Client Name	Civil Hospital-P	Specimen Received	01/01/2019
Age/Sex	28 Years/Male		Gurgaon	Specimen Type	Tissue
Patient ID	011901010098	Client Code	MolQ1681P	Collection Date	01/01/2019
Specimen ID	MOLQ/B-03/19	Ref. Doctor	DR SABINA BANSAL	Report Date	04/01/2019

SURGICAL PATHOLOGY REPORT

Sebaceous Cyst of Neck

DIAGNOSIS

Benign Mesenchymal Lesion

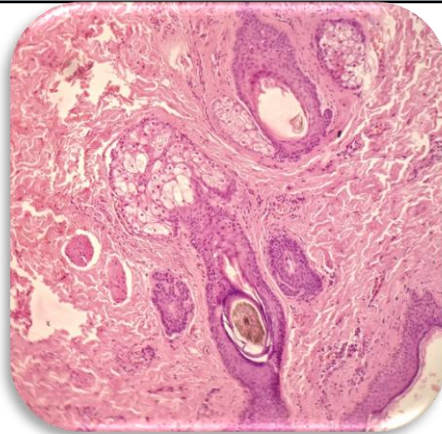

SPECIMEN

Sebaceous Cyst of Neck

GROSS

Received multiple greyish white tissue piece measuring 3x2cm .

Microscopy

1. Section examined shows squamous lining epithelial with round nucleus.
2. Deeper tissue shows fibro collagenous tissue, hair follicles, sebaceous glands, inflammatory cells, RBCs and blood vessels.

Note : All biopsy specimen will be stored for 15 (fifteen)days, block and slides for 5(five) years only from the time of receipt at the laboratory. No request ,for any of the above ,will be entertained after the due date.

Reference

- i) Rosai and Ackerman's Surgical Pathology.
- ii) Modern Surgical Pathology.

Gulshan Yadav, MD
Consultant Pathologist