

Patient Name	Mrs. MAMTA	Client Name	Civil Hospital-P	Specimen Received	31/12/2018
Age/Sex	59/F		Gurgaon	Specimen Type	Tissue
Patient ID	011812310136	Client Code	MolQ1681P	Collection Date	31/12/2018
Specimen ID	MOLQ/B-1527/18	Ref. Doctor	DR ALKA SINGH	Report Date	04/01/2019

SURGICAL PATHOLOGY REPORT

Uterus

DIAGNOSIS

CHRONIC CERVICITIS

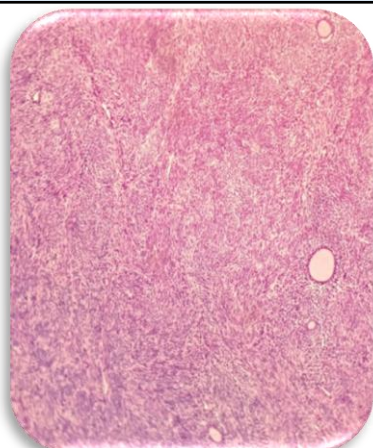

SPECIMEN

Uterus

GROSS

Received 10.1 x 4.2 cm uterus with cervix.

Microscopy

Section examined shows

1. Endometrium with proliferative phase
2. Myometrium with muscle bundles
3. Cervix with mononuclear inflammatory cells and epidermalization.

Note : All biopsy specimen will be stored for 15 (fifteen) days, block and slides for 5 (five) years only from the time of receipt at the laboratory. No request, for any of the above, will be entertained after the due date.

Reference

- i) Rosai and Ackerman's Surgical Pathology.
- ii) Modern Surgical Pathology.

Gulshan Yadav, MD
Consultant Pathologist