

Patient Name	MANZOOR AHMAD RAWALPORA	Client Name	Tantray Labs, Jammu & Kashmir	Specimen Received	29/12/2018
Age/Sex	27 YRS/M	Client Code		Specimen Type	Tissue
Patient ID	011812290016	Ref. Doc		Collection Date	29/12/2018
Specimen ID	MOLQ/B-1505/18			Report Date	03/01/2019

SURGICAL PATHOLOGY REPORT

Cystic lesion ?

DIAGNOSIS

BENIGN HYPERKERATOTIC LESION

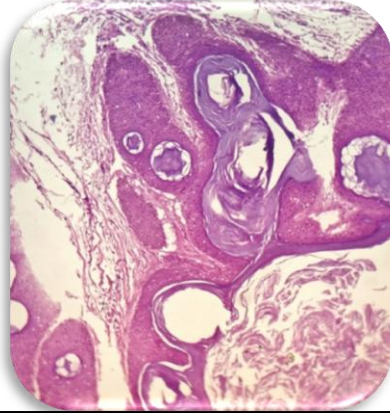

SPECIMEN

Cystic lesion ?

GROSS

Received 2.5x2cm yellowish tissue piece with skin.

Microscopy

1. Section examined shows squamous lining epithelium with round nucleus with hyperkeratosis and parakeratosis.

Deeper tissue shows fibro collagenous tissue and blood vessels.

Note : All biopsy specimen will be stored for 15 (fifteen) days, block and slides for 5 (five) years only from the time of receipt at the laboratory. No request ,for any of the above will be entertained after the due date.

Reference

- i) Rosai and Ackerman's Surgical Pathology.
- ii) Modern Surgical Pathology.

**Gulshan Yadav, MD
Consultant Pathologist**