

Patient Name	Ms. SARITA	Client Name	Soni Diagnostic, Gurgaon	Specimen Received	28/12/2018
Age/Sex	20/F	Client Code	MOLQ1082CM	Specimen Type	Tissue
Patient ID	011812280120	Ref. Doctor		Collection Date	28/12/2018
Specimen ID	MOLQ/B-1502-18			Report Date	01/01/2019

SURGICAL PATHOLOGY REPORT

LEFT TYMPHOPLASTY

DIAGNOSIS

BENIGN FIBRO COLLAGENOUS TISSUE WITH INFLAMMATION.

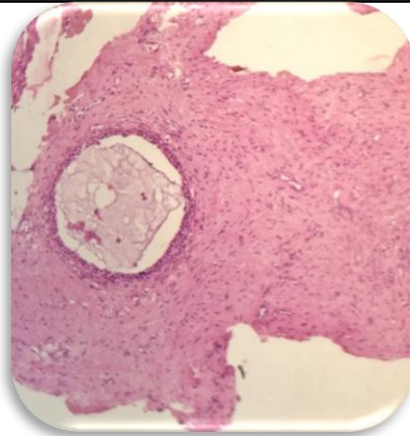

SPECIMEN

Left Tymphoplasty

GROSSING

Received multiple greyish white tissue piece.

Microscopy

1. Section examined shows fibro collagenous tissue, blood vessels and glands.
2. No malignant and no granuloma seen.

Note : All biopsy specimen will be stored for 15 (fifteen) days, block and slides for 5 (five) years only from the time of receipt at the laboratory. No request for any of the above will be entertained after the due date.

Reference

- i) Rosai and Ackerman's Surgical Pathology.
- ii) Modern Surgical Pathology

Gulshan Yadav, MD
Consultant Pathologist