

Patient Name	FAYAZ AH	Client Name	Patients Care Clinical	Specimen Received	28/12/2018
Age/Sex	38 YRS/M		Laboratory, Jammu & Kashmir	Specimen Type	Tissue
Patient ID	011812280089	Client Code		Collection Date	28/12/2018
Specimen ID	MOLQ/B-1510/18	Ref. Doctor		Report Date	01/01/2019

SURGICAL PATHOLOGY REPORT

GALL BLADDER.

DIAGNOSIS

CHOLECYSTITIS AND CHOLELITHIASIS.

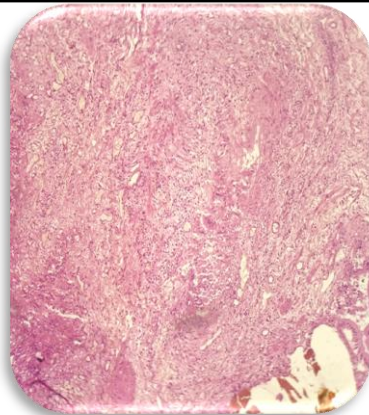

SPECIMEN

Gall Bladder.

GROSS

Received 6.2x2.3cm long gall bladder. Cut section shows stones.

Microscopy

1. Section examined shows ulcerative mucosa and rokitansky aschoff sinus with fibrocollagenous tissue and inflammatory cells .

Note : All biopsy specimen will be stored for 15 (fifteen)days, block and slides for 5(five) years only from the time of receipt at the laboratory. No request ,for any of the above ,will be entertained after the due date.

Reference

- i) Rosai and Ackerman's Surgical Pathology.
- ii) Modern Surgical Pathology.

**Gulshan Yadav, MD
Consultant Pathologist**