

<b>Patient Name</b>	Mrs. SANGITA	<b>Client Name</b>	Civil Hospital-P	<b>Specimen Received</b>	28/12/2018
<b>Age/Sex</b>	27/F		Gurgaon	<b>Specimen Type</b>	Tissue
<b>Patient ID</b>	011812280042	<b>Client Code</b>	MolQ1681P	<b>Collection Date</b>	27/12/2018
<b>Specimen ID</b>	MOLQ/B-1503-18	<b>Ref. Doctor</b>	DR.BALWINDER SINGH	<b>Report Date</b>	01/01/2019

## SURGICAL PATHOLOGY REPORT

Lipoma

### DIAGNOSIS

### FIBROLIPOMA

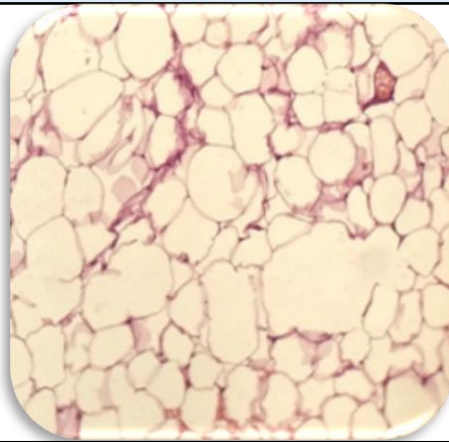

#### SPECIMEN

Lipoma

#### GROSSING

Received 5x4cm yellowish tissue piece.

#### Microscopy

- Section examined shows mature adipose cells with fibrocollagenous tissue with blood vessels.

**Note :** All biopsy specimen will be stored for 15 (fifteen) days, block and slides for 5 (five) years only from the time of receipt at the laboratory. No request for any of the above will be entertained after the due date.

#### Reference

- Rosai and Ackerman's Surgical Pathology.
- Modern Surgical Pathology

**Gulshan Yadav, MD**  
Consultant Pathologist