

Patient Name	Mrs NASEEMA-7156	Client Name	Patients Care Clinical	Specimen Received	27/12/2018
Age/Sex	38/F		Laboratory,	Specimen Type	Tissue
Patient ID	011812270079		Jammu & Kashmir3	Collection Date	27/12/2018
Specimen ID	MOLQ/B-1492-18	Client Code		Report Date	31/12/2018
		Ref. Doctor			

SURGICAL PATHOLOGY REPORT

Lipoma right side arm.

DIAGNOSIS

LIPOMA

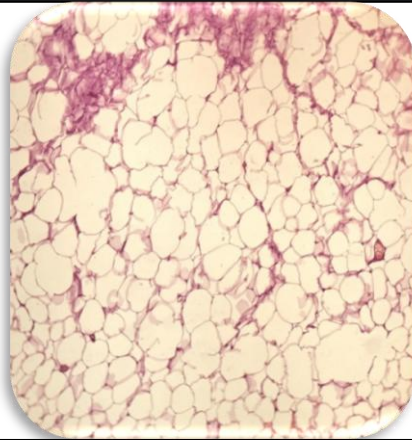

SPECIMEN

Lipoma right side arm.

GROSSING

Received 8x8cm long yellowish tissue piece.

Microscopy

- Section examined shows mature adipose cells with duct, fibrocollagenous tissue and blood vessels.

Note : All biopsy specimen will be stored for 15 (fifteen) days, block and slides for 5 (five) years only from the time of receipt at the laboratory. No request for any of the above will be entertained after the due date.

Reference

- Rosai and Ackerman's Surgical Pathology.
- Modern Surgical Pathology

Gulshan Yadav, MD
Consultant Pathologist