

<b>Patient Name</b>	Miss. VINEETA	<b>Client Name</b>	Raghav Diagnostics Lab,	<b>Specimen Received</b>	27/12/2018
<b>Age/Sex</b>	18/F		Gurgaon	<b>Specimen Type</b>	Tissue
<b>Patient ID</b>	011812270045	<b>Client Code</b>	MolQ1823P	<b>Collection Date</b>	27/12/2018
<b>Specimen ID</b>	MOLQ/B-1494/18	<b>Ref. Doctor</b>		<b>Report Date</b>	31/12/2018

## SURGICAL PATHOLOGY REPORT

### APPENDIX.

#### DIAGNOSIS

**ACUTE APPENDICITIS.**

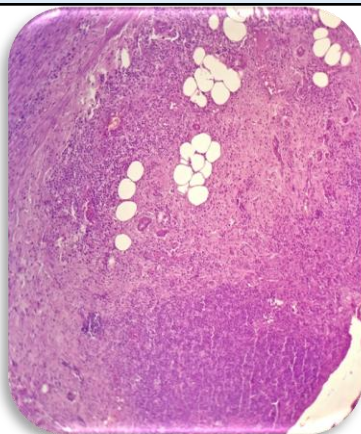

#### SPECIMEN

Appendix.

#### GROSS

Received 5.2x1.1cm long appendix. Cut section shows fecolith .

#### Microscopy

1. Section examined shows lymphoid follicles with ulcerative mucosa. Deeper tissue shows inflammatory cells.

**Note :** All biopsy specimen will be stored for 15 (fifteen)days, block and slides for 5(five) years only from the time of receipt at the laboratory. No request ,for any of the above ,will be entertained after the due date.

#### Reference

- i) Rosai and Ackerman's Surgical Pathology.
- ii) Modern Surgical Pathology.

A handwritten signature in black ink, appearing to read 'Gulshan', written over a light blue rectangular background.

**Gulshan Yadav, MD  
Consultant Pathologist**