

<b>Patient Name</b>	AB RAZAK DAR	<b>Client Name</b>	Tantray Labs, Jammu & Kashmir	<b>Specimen Received</b>	20/12/2018
<b>Age/Sex</b>	55/M			<b>Specimen Type</b>	Tissue
<b>Patient ID</b>	011812200081	<b>Client Code</b>		<b>Collection Date</b>	20/12/2018
<b>Specimen ID</b>	MOLQ/B-1444/18	<b>Ref. Doctor</b>		<b>Report Date</b>	24/12/2018

## SURGICAL PATHOLOGY REPORT

### GALL BLADDER.

#### DIAGNOSIS

**CHOLECYSTITIS AND CHOLELITHIASIS.**

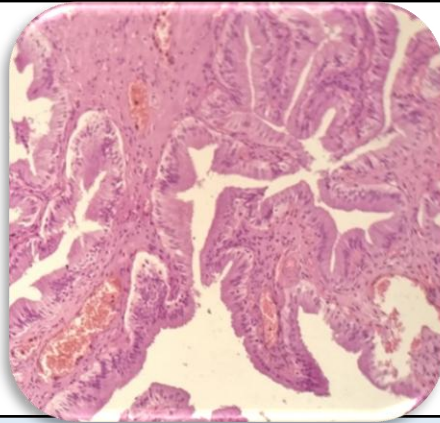

#### **SPECIMEN**

Gall Bladder.

#### **GROSS**

Received 7.5 x 1.5 cm long gall bladder. Cut section shows stones.

#### **Microscopy**

1. Section examined shows ulcerative mucosa and Rokitansky-Aschoff sinuses with fibrocollagenous tissue and inflammatory cells.

**Note :** All biopsy specimen will be stored for 15 (fifteen) days, block and slides for 5 (five) years only from the time of receipt at the laboratory. No request, for any of the above, will be entertained after the due date.

#### **Reference**

- i) Rosai and Ackerman's Surgical Pathology.
- ii) Modern Surgical Pathology.

A handwritten signature in black ink, appearing to read 'Gulshan', written over a light blue rectangular background.

**Gulshan Yadav, MD  
Consultant Pathologist**