Patient Name	Mrs SHREE DEVI	<b>Client Name</b>	Accurate Path (C),	Specimen Received	25/12/2018
Age/Sex	40 YRS /F		Agra	Specimen Type	Tissue
Patient ID	011812260001	Client Code		<b>Collection Date</b>	25/12/2018
Specimen ID	MOLQ/B-1483/18	Ref. Doctor	DR JYOTI GUPTA M D	Report Date	27/12/2018

## **SURGICAL PATHOLOGY REPORT**

Breast lump.

### **DIAGNOSIS**

# **FIBROADENOMA**

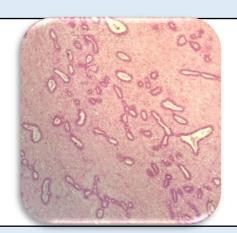

### **SPECIMEN**

Breast lump.

### **GROSS**

Received 4.1x2.5cm greyish white tissue piece.

### Microscopy

- 1. Section examined shows cystically dilated ducts with cuboidal epithelium with small round nucleus surrounded by fibro collagenous tissue. No granuloma seen.
- 2. No malignant cells seen.

Note: All biopsy specimen will be stored for 15 (fifteen)days, block and slides for 5(five) years only from the time of receipt at the laboratory. No request ,for any of the above ,will be entertained after the due date.

#### Reference

- i) Rosai and Ackerman's Surgical Pathology.
- ii) Modern Surgical Pathology.

Gulshan Yadav, MD Consultant Pathologist

Report generated at MolQ Laboratory, Gurgaon