Patient Name Mrs. SUNIL W/O SATISH Client Name Health Medicos, Specimen Received 25/12/2018 Age/Sex 35 Years/Female Rohtak Specimen Type Tissue Patient ID 011812250173 **Client Code** MolQ1394CM **Collection Date** 25/12/2018 MOLQ/B-1473/18 Specimen ID Report Date 27/12/2018

SURGICAL PATHOLOGY REPORT

ENDOMETRIUM

DISORDERED PROLIFERATIVE PHASE.

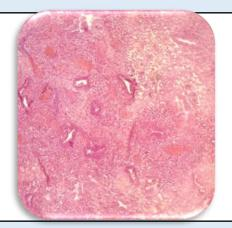

SPECIMEN

Endometrium

GROSS

Received very tiny tissue piece.

Microscopy

- 1. Section examined shows small endometrial glands having cuboidal to columnar lining epithelial with vacuoles.
- 2. Stroma shows mononuclear inflammatory cells.
- 3. No malignant and no granuloma seen.

Note: All biopsy specimen will be stored for 15 (fifteen) days, block and slides for 5 (five) years only from the time of receipt at the laboratory. No request for any of the above, will be entertained after the due date.

Reference

- i) Rosai and Ackerman's Surgical Pathology.
- ii) Modern Surgical Pathology.

Gulshan Yadav, MD Consultant Pathologist

Report generated at MolQ Laboratory, Gurgaon